

The Spine Journal 6 (2006) 212-216



FACES OF SPINE CARE

From Surgical Pathology...

Where a nerve root mass has arthritic origin

A 56-year-old woman, who had had low back pain for 15 years, presented for care because of severe pain down both legs, along the lumbar 5 (L5) dermatome, of 6 months duration. Her deep tendon reflexes and peripheral circulation were normal. She had a normal range of flexion and extension, associated with pain, especially on extension. Her sensation was reduced in the L5 dermatome of the right leg, and her power in the right extensor hallucis longus and extensor digitorum longus was slightly decreased (Figs. 1 and 2).

We performed decompressive laminectomy, medial facetectomies, and foraminotomies at L4–L5. A 1.5-cm mass encircling the right L5 traversing nerve root was identified. The lesion compressed and medially displaced the right L5 traversing nerve root. Although dissection of the L5 nerve root was difficult, complete excision was achieved. The cystic mass did not communicate with the adjacent facet joint (Fig. 3).

Synovial cysts are commonly found in the region of peripheral joints and tendon sheaths [1]. In 1950, Vosschulte and Borger were the first to report nerve root compression secondary to juxtafacet cysts [2]. Synovial or ganglion cysts have been found in the facet region, ligamentum flavum, interspinous ligament, lumbar annulus, and the quadrate ligament of the odontoid [3,4]. They have been called

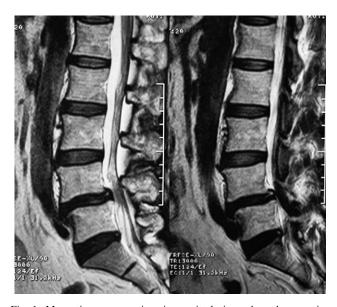

Fig. 1. Magnetic resonance imaging sagittal views show degenerative spondylolisthesis at L4–L5.

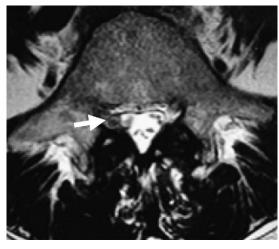

Fig. 2. Axial T2-weighted magnetic resonance imaging shows an abnormal signal with double contour (arrow) along the margin of the L5 pedicle in close apposition to the dural sac.

synovial cysts, ganglion cysts, juxtafacet cysts [5], and spinal degenerative articular cysts [6].

Synovial cysts, unlike ganglion cysts, have a synovial lining. Usually, they are filled with clear, serous or xanthochromic fluid and are sometimes in continuity with the synovium of a joint. Lumbar intraspinal synovial cysts most often occur at L4–L5 and occasionally at L5–S1 and L3–L4 [7]. Greater joint motion may predispose the L4–L5 facet joint to arthritis, degenerative spondylolisthesis, and cyst formation [5,8,9]. Other possible pathogenic mechanisms include: myxoid degeneration of periarticular fibrous tissue after trauma; increased secretion by fibroblasts; growth of developmental synovial rests; and proliferation of pluripotential mesenchymal cells [10].

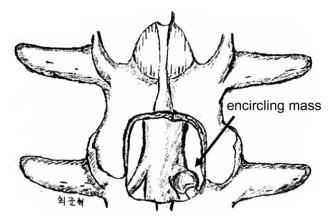

Fig. 3. Sketch created by the surgeon, illustrating the nuances of the surgical anatomy.

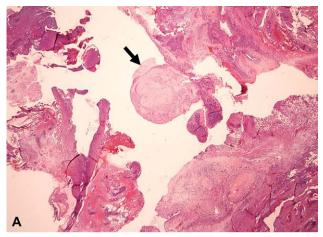

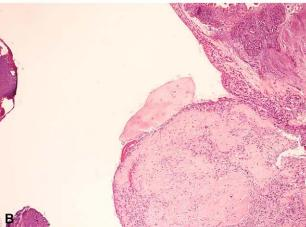

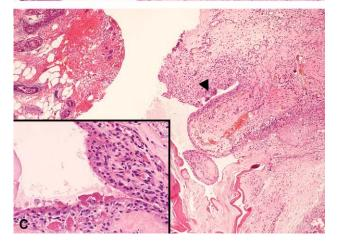

Fig. 4. Photomicrographs of the lesion stained with hematoxylin and eosin, at $40\times$ magnification (A) show an ill-defined cystic space, lined by articular cartilage (arrow in A, magnified to $200\times$ in B) and synovial cells (at $200\times$ in C with inset to $350\times$).

On magnetic resonance imaging, a synovial cyst appears typically as an extradural, well-circumscribed structure arising adjacent to the facet joint [11–13]. The signal intensity is reported to be highly variable. Generally, on T1- and T2-weighted images, the cystic cavity demonstrates greater signal intensity than does the cerebrospinal fluid, because of the slightly proteinaceous content of the cystic material. However, low-intensity signals may be observed in cysts calcifications in their walls [14]. Hemorrhage can make

the signal intensity of the cyst higher than that of cerebrospinal fluid on all sequences because of the paramagnetic effect of methemoglobin [12]. However, magnetic resonance imaging frequently reveals only a soft-tissue mass or abnormal signal, as in our case, without typical appearance of a cyst.

Treatment of synovial cysts may consist of noninvasive measures, percutaneous aspiration with or without injection, or surgical resection with or without fusion, depending upon clinical circumstances [14–17].

From our search of the literature and personal knowledge, a synovial cyst forming an encircling mass around the traversing nerve root without any communication with the adjacent facet joint is a highly unusual finding. Synovial cyst should be considered in the differential diagnosis in a patient who has an apparent mass in a nerve root, even if there is no communication with the adjacent facet joint.

Jae Young Choi, MD Se Hoon Kim, MD, PhD Kyeong Hoon Sung, MD Seoul, Korea

References

- Soren A. Pathogenesis and treatment of ganglion. Clin Orthop 1966;48:173–9.
- [2] Vosschulte K, Borger G. The inflammatory processes in sciatica due to intervertebral disk hernia. Med Monatsschr 1950;4:371–5.
- [3] Abdullah AF, Chambers RW, Daut DP. Lumbar nerve root compression by synovial cysts of the ligamentum flavum: report of four cases. J Neurosurg 1984;60:617–20.
- [4] Azzam CJ. Midline lumbar ganglion/synovial cyst mimicking an epidural tumor: case report and review of pathogenesis. Neurosurgery 1988;23:232–4.
- [5] Goffin J, Wilms G, Plets C, Bruneel B, Casselman J. Synovial cyst at the C1–C2 junction. Neurosurgery 1992;30:914–6.
- [6] Sabo RA, Tracy PT, Weinger JM. A series of 60 juxtafacet cysts: clinical presentation, the role of spinal instability, and treatment. J Neurosurg 1996;85:560–5.
- [7] Onofrio BM, Mih AD. Synovial cysts of the spine. Neurosurgery 1988;22:642–7.
- [8] Budris DM. Radiologic case study: intraspinal lumbar synovial cyst. Orthopedics 1991;14:613, 618–20.
- [9] Kao CC, Uihlein A, Bickel WH, Soule EH. Lumbar intraspinal extradural ganglion cyst. J Neurosurg 1968;29:168–72.
- [10] Rosenblum J, Mojtahedi S, Foust RJ. Synovial cysts in the lumbar spine: MR characteristics. AJNR 1989;10:S94.
- [11] Awwad EE, Martin DS, Smith KR Jr, Bucholz RD. MR imaging of lumbar juxtaarticular cysts. J Comput Assist Tomogr 1990;14:415–7.
- [12] Jackson DE Jr, Atlas SW, Mani JR, Norman D. Intraspinal synovial cysts: MR imaging. Radiology 1989;170:527–30.
- [13] Yuh WT, Drew JM, Weinstein JN, et al. Intraspinal synovial cysts. Magnetic resonance evaluation. Spine 1991;16:740–5.
- [14] Liu SS, Williams KD, Drayer BP, Spetzler RF, Sonntag VK. Synovial cysts of the lumbosacral spine: diagnosis by MR imaging. AJNR 1989;10:1239–42.
- [15] Abrahams JJ, Wood GW, Eames FA, Hicks RW. CT-guided needle aspiration biopsy of an intraspinal synovial cyst (ganglion): case report and review of the literature. AJNR 1988;9:398–400.
- [16] Bjorkengren AG, Kurz LT, Resnick D, Sartoris DJ, Garfin SR. Symptomatic intraspinal synovial cyst: opacification and treatment by percutaneous injection. AJR 1987;149:105–7.
- [17] Yarde WL, Arnold PM, Kepes JJ, O'Boynick PL, Wilkinson SB, Batnitzky S. Synovial cysts of the lumbar spine: diagnosis, surgical management, and pathogenesis. Report of eight cases. Surg Neurol 1995;43:459–65.